International Journal of Medical Science and Clinical Research Studies

ISSN(print): 2767-8326, ISSN(online): 2767-8342

Volume 04 Issue 04 April 2024

Page No: 614-616

DOI: https://doi.org/10.47191/ijmscrs/v4-i04-4, Impact Factor: 7.949

Updates in Diagnosis and Management of Forearm Compartment Syndrome

Alexis Andrei Granados Flores¹, Rodrigo Rueda De León Serna², Dorian Iván Arriola Ríos³, José Roberto González Soto⁴, Daniel Fernando Narvaez Hernandez⁵, Sara Fernanda Díaz Villota⁶, Diana Itzel Tene Corona⁷, Yurani urbano urbano⁶, Lourdes Montserrath Brito Piñan⁸

¹Hospital General Regional No. 66. IMSS. Ciudad Juárez, Chihuahua, México. ORCID: [0009-0006-3605-1581] ²Hospital General "Dr. Rubén Leñero", CDMX, ORCID: [0009-0005-3275-0759]

³Hospital General Regional No. 66. IMSS. Ciudad Juárez, Chihuahua, México. ORCID: [0009-0008-6551-4084]

⁴Hospital General Regional No. 66. IMSS. Ciudad Juárez, Chihuahua, México. ORCID: [0009-0000-1870-731X],

⁵Hospital General Dr. Ruben Leñero, Ciudad de México ORCID: [0009-0009-5485-6369]

⁶Fundación universitaria san Martín

⁷Hospital General de Zona No. 1 IMSS. Villa de Álvarez, Colima, México. ORCID: [0000-0002-1018-8583] ⁸Hospital General de Toluca ISSSTE ORCID: [0009-0005-7153-1559]

| ABSTRACT | ARTICLE DETAILS |
|--|--------------------------------------|
| In children, compartment syndrome of the forearm often arises from supracondylar fractures, whereas in adults, distal radius fractures are the predominant cause. In 48% of instances, diagnosis was based exclusively on clinical assessment, while in the remaining 52% of cases, a combination of intracompartmental pressure measurement and clinical assessment was used. Several methods, including wick catheters, slit catheters, the Whitesides method, and the Stryker compartment pressure measurement device, were employed to measure intracompartmental pressure. The treatment approach of choice was fasciotomy, with a preference rate of 73%. Out of all the patients that needed wound management, postfasciotomy skin grafting was essential in 61% of them, while secondary closure was done in 39% of cases. The most prevalent consequence, observed in 21% | Published On: 02 April 2024 |
| of patients, was neurological impairment. | Available on: https://ijmscr.org/ |
| | |

KEYWORDS: Compartment Syndrome, Forearm, Treatment

INTRODUCTION

Accurately determining the exact occurrence of forearm compartment syndrome is challenging, but it is definitely linked to fractures of the forearm and the distal radius. Elliott and Johnstone documented that 23% of cases of forearm compartment syndromes resulted from soft tissue injuries that did not involve fractures, while 18% were attributed to fractures. Currently, there is a scarcity of evidence about the etiology, management, techniques for wound closure, functional prognosis, and comorbidities associated with forearm compartment syndrome $^{1-3}$.

DISCUSSION

Forearm compartment syndrome is often caused by fracture, which is one of the most common etiologies linked with this condition. Based on our analysis of papers, distal radius fractures were shown to be the most common cause of forearm compartment syndrome. These fractures accounted for 37.5% of all fractures related with compartment syndromes in the forearm and 14.3% of all causes overall. In a study of 164 instances of acute compartment syndrome including all limbs, McQueen et al reported comparable figures. Supracondylar fractures accounted for 8 out of the 12 pediatric cases, consistent with traditional statistics. However, it seems that supracondylar fractures may not be the most common. The etiology of forearm compartment syndrome in pediatric patients, as it was historically seen. In a study conducted by Grottkau et al, they examined 131 pediatric cases of compartment syndrome from the National Pediatric Trauma Registry. They found that 74% of the cases had fractures in the forearm of the upper extremity, whereas only 15% were caused by supracondylar fractures. Bae et al. (2018) conducted a study on 33 consecutive pediatric patients, in which they observed 36 cases of acute

Updates in Diagnosis and Management of Forearm Compartment Syndrome

compartment syndrome. They documented 18 instances of upper extremity injuries, out of which 10 were cases following fractures ⁴⁻⁶.

Bae et al. proposed that the decrease in supracondylar fracture-related compartment syndrome may be attributed to advances in fracture treatment, including the widespread adoption of percutaneous pin fixation and cast immobilization with the elbow flexed no more than 90°. Neuroleptic malignant syndrome is a seldom-discussed etiology of forearm compartment syndrome. Individuals below the age of 35 who experience high-energy traumas and polytrauma are more susceptible to developing forearm compartment syndrome. Furthermore, Hwang et al observed that patients who experienced a distal radius fracture together with an accompanying elbow injury had a 15% occurrence of compartment syndrome, which is significantly higher than the 0.25% probability of developing compartment syndrome following a distal radius fracture alone. Compartment syndrome is often diagnosed through a thorough clinical examination that relies on a high level of suspicion. However, further tests can be used to support the diagnosis. Removing any tight bandages is an essential step to enable a precise evaluation of the limb. Regarding the utilization of compartment pressures, there was a virtually equal distribution between the number of patients diagnosed through clinical examination and those diagnosed through the addition of intracompartmental pressures. While some authors may have deemed intracompartmental pressures as superfluous for diagnosis, it is widely recommended to utilize them in obtunded individuals, polytrauma cases, and patients with ambiguous clinical signs. Different skin incisions were employed for performing a volar compartment forearm fasciotomy. The standard volar incision starts 1 cm above and 2 cm to the side of the medial epicondyle. It then crosses diagonally over the front part of the elbow and the palm side of the movable wad. The cut follows a curved path towards the center, intersecting the middle and lower third of the forearm. The cut is extended in a direction towards the ulnar side of the palmaris longus tendon to prevent damage to the palmar cutaneous branch of the median nerve. The surgical cut intersects the fold of the wrist at a specific angle and continues into the middle of the palm to perform a simultaneous procedure for releasing the carpal tunnel. Additional, infrequently used surgical cuts include the volar ulnar incision, which originates on the radial side of the flexor carpi ulnaris and extends to the medial epicondyle of the humerus, as well as the zigzag incision. When there is a forearm compartment that includes both the volar and dorsal compartments, it is advisable to release the volar compartment first. Releasing the volar compartment frequently relieves pressure in the dorsal compartment ^{7, 8}. Hence, it is imperative to have a compartment pressure measuring apparatus on hand in order to facilitate the measurement of dorsal compartment pressure following volar

fasciotomy. If there is no enhancement in pressure measurement, a dorsal fasciotomy is required ⁹.

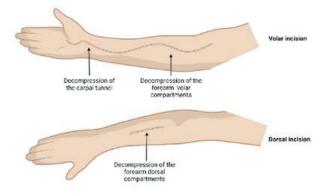

Figure 1. Incision for compartment syndrome

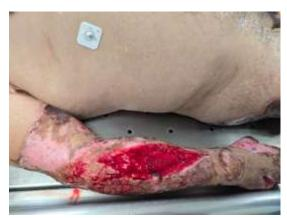

Figure 2. Fasciotomy

CONCLUSION

the incidence of forearm compartment syndrome was determined to be 42%, with neurological impairments being the most frequently observed consequence according to various research. Decompressing earlier will reduce the occurrence of these consequences.

REFERENCES

- I. McMillan, T. E., Gardner, W. T., Schmidt, A. H., & Johnstone, A. J. (2019). Diagnosing acute compartment syndrome—where have we got to?. International orthopaedics, 43, 2429-2435.
- II. Elliott, K. G., & Johnstone, A. J. (2003). Diagnosing acute compartment syndrome. The Journal of Bone & Joint Surgery British Volume, 85(5), 625-632.
- III. Leversedge, F. J., Moore, T. J., Peterson, B. C., & Seiler III, J. G. (2011). Compartment syndrome of the upper extremity. The Journal of hand surgery, 36(3), 544-559.
- IV. Yang, S., Wang, T., Long, Y., Jin, L., Zhao, K., Zhang, J., ... & Hou, Z. (2023). The impact of bothbone forearm fractures on acute compartment syndrome: An analysis of predisposing factors. Injury, 54(8), 110904.
- V. Ali, P., Santy-Tomlinson, J., & Watson, R. (2014). Assessment and diagnosis of acute limb

Updates in Diagnosis and Management of Forearm Compartment Syndrome

compartment syndrome: A literature review. International Journal of Orthopaedic and Trauma Nursing, 18(4), 180-190.

- VI. Grottkau, B. E., Epps, H. R., & Di Scala, C. (2005). Compartment syndrome in children and adolescents. Journal of pediatric surgery, 40(4), 678-682.
- VII. De Billy, B., Gindraux, F., & Langlais, J. (2014). Osteotomy and fracture fixation in children and teenagers. Orthopaedics & Traumatology: Surgery & Research, 100(1), S139-S148.
- VIII. Hwang, R. W., de Witte, P. B., & Ring, D. (2009). Compartment syndrome associated with distal radial fracture and ipsilateral elbow injury. JBJS, 91(3), 642-645.
- IX. Syme, J. E. L. (2021). Compartment Syndrome and Fasciotomies. Interventional Critical Care: A Manual for Advanced Practice Providers, 433-440.